BEFORE

AFTER

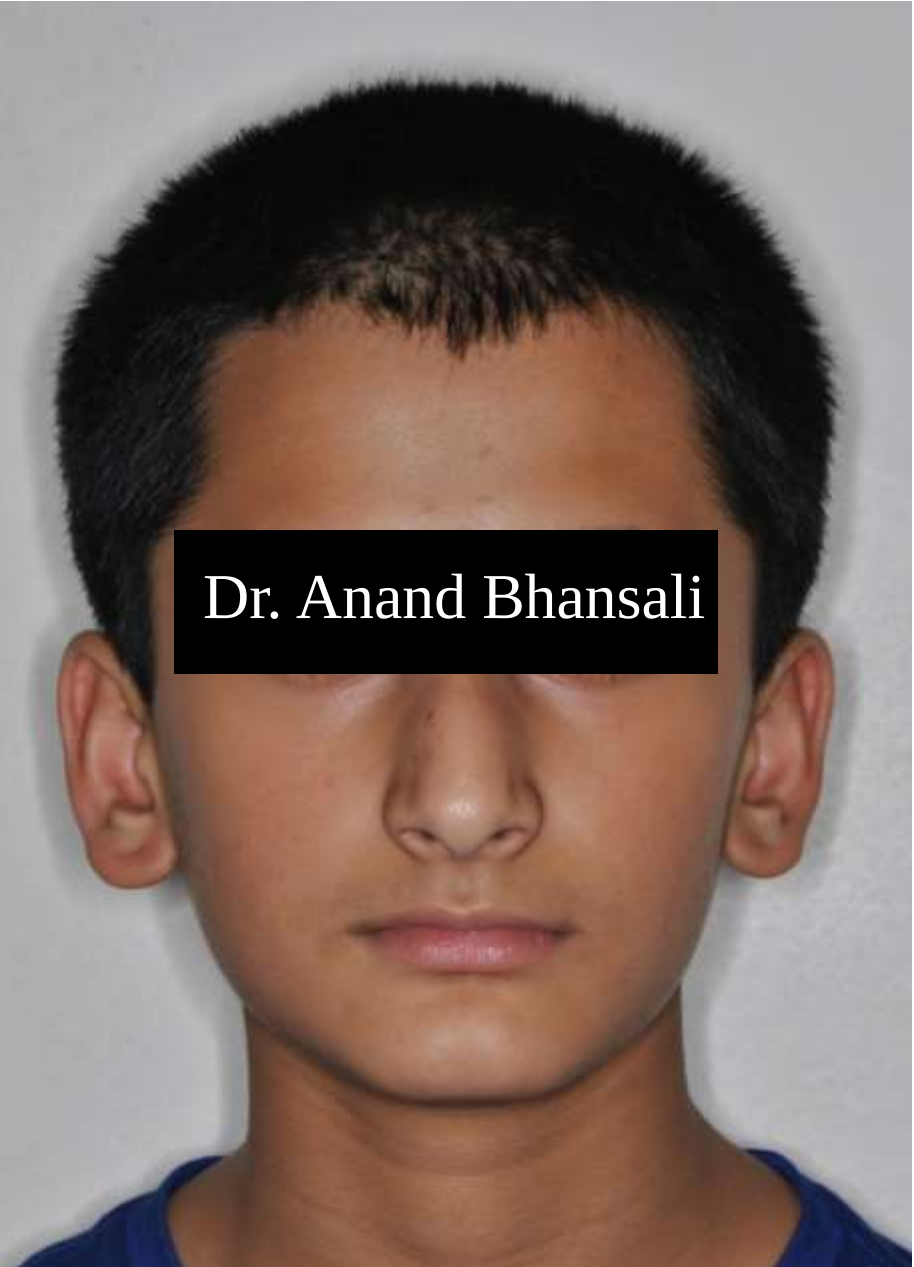

A frontal portrait of a man with a receding hairline. The hair is dark and short. A black rectangular box is placed over the forehead area.

Dr. Anand Bhansali

A frontal portrait of the same man, showing the results of a hair transplant. The hairline is significantly improved, with hair filling in the previously receding areas. A black rectangular box is placed over the forehead area.

Dr. Anand Bhansali

BEFORE

Dr. Anand Bhansali

AFTER

Dr. Anand Bhansali

BEFORE

AFTER

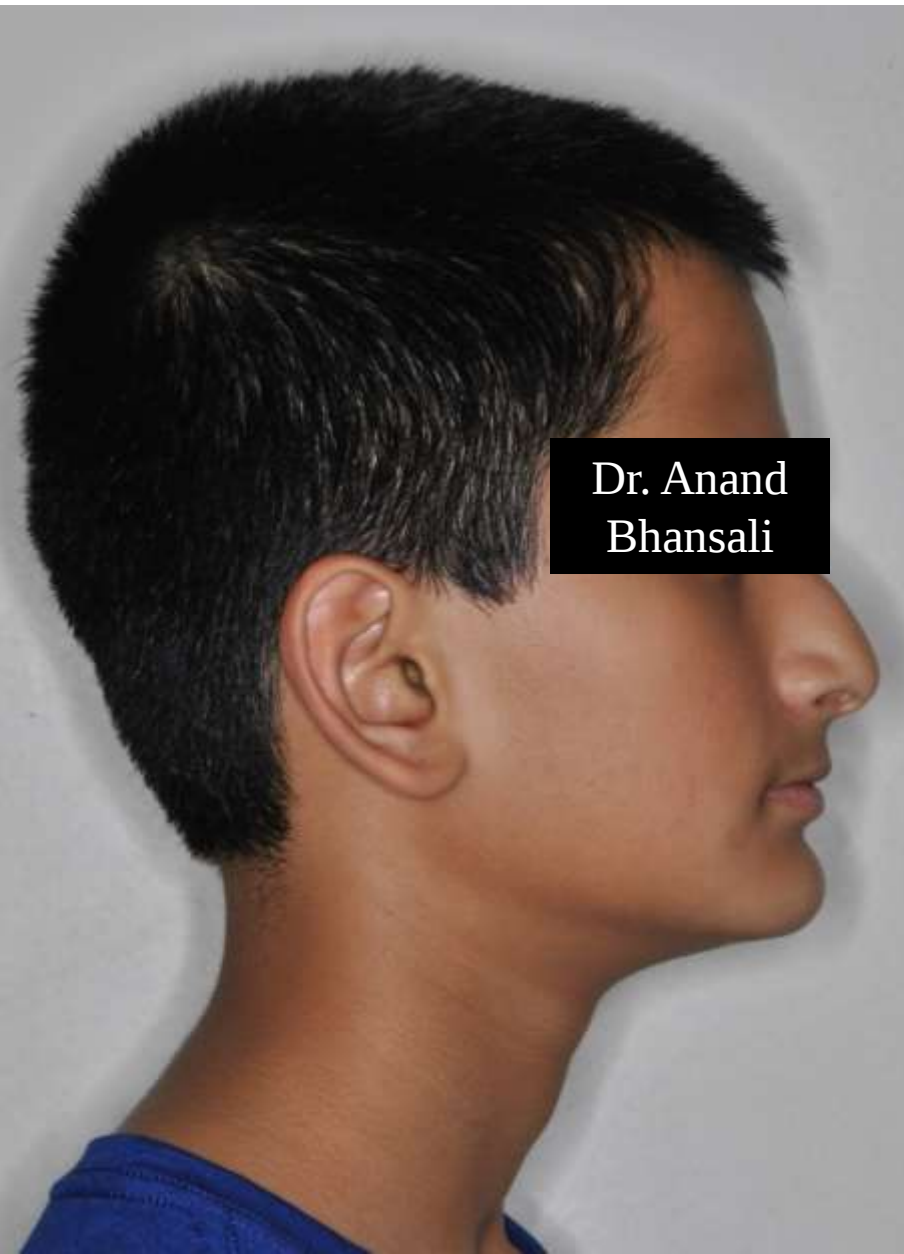

A profile photograph of a man's head and neck, facing right. He has short, dark hair. The image is labeled 'BEFORE' in a blue box at the top. A black text box with white text is overlaid on the right side of the image.

Dr. Anand
Bhansali

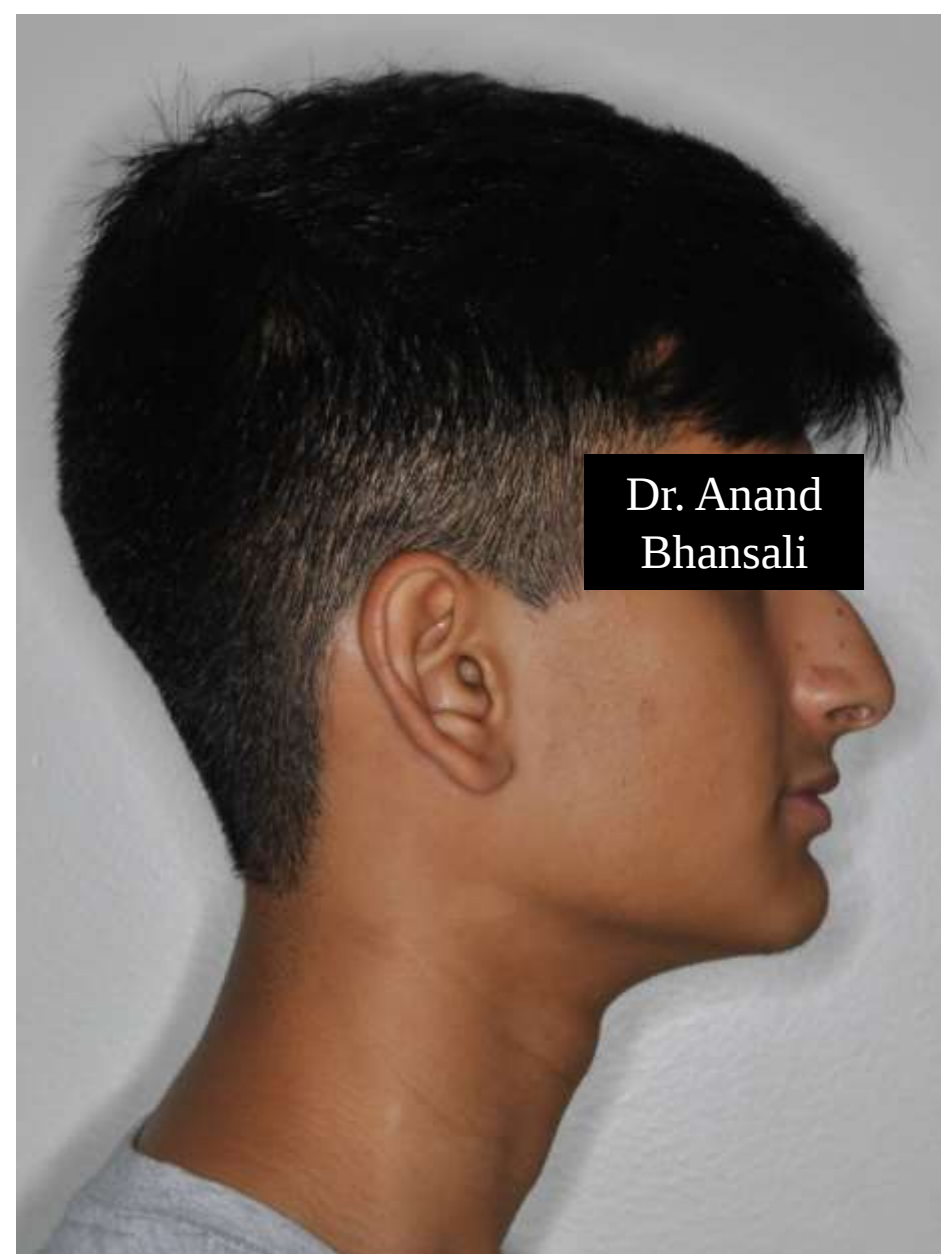

A profile photograph of the same man's head and neck, facing right, after a procedure. He has the same short, dark hair. The image is labeled 'AFTER' in a blue box at the top. A black text box with white text is overlaid on the right side of the image.

Dr. Anand
Bhansali

BEFORE

AFTER

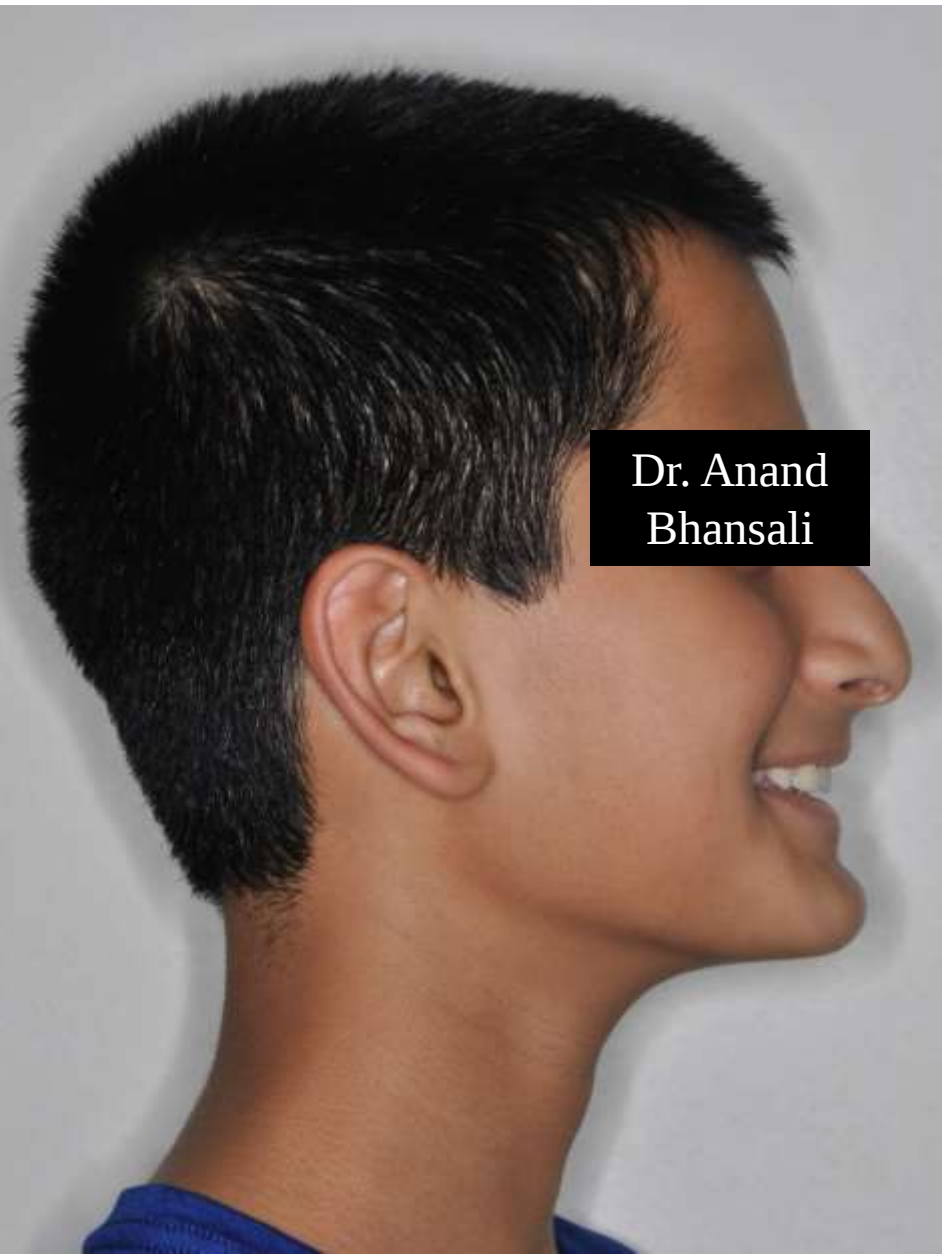

A profile photograph of a man's head and neck, facing right. He has short, dark hair and is smiling. The background is a plain, light-colored wall. A black rectangular box with white text is overlaid on the right side of the image.

Dr. Anand
Bhansali

A profile photograph of the same man's head and neck, facing right, after a procedure. He has the same short, dark hair and is smiling. The background is a plain, light-colored wall. A black rectangular box with white text is overlaid on the right side of the image.

Dr. Anand
Bhansali



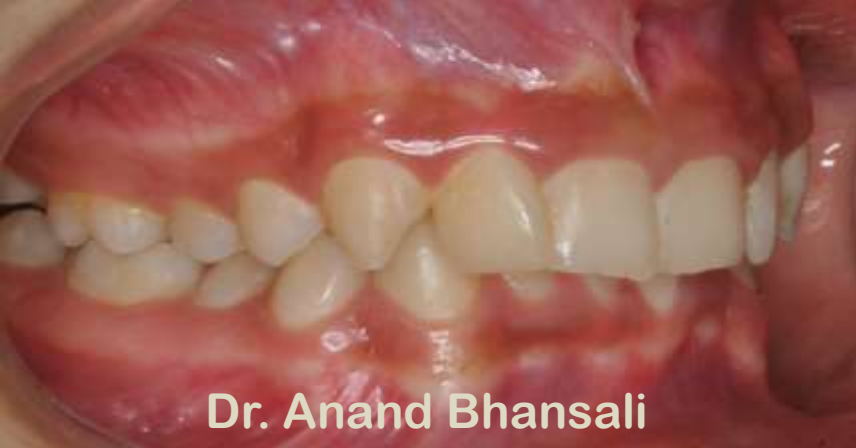

Dr. Anand Bhansali



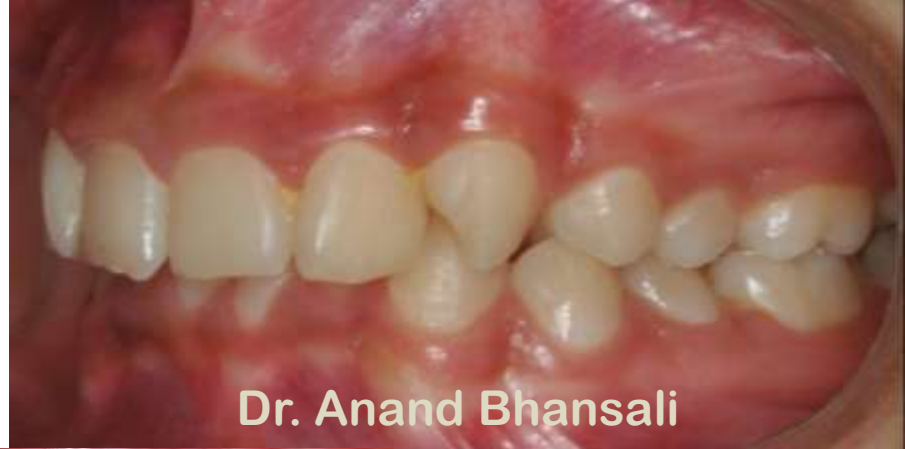

Dr. Anand Bhansali

BEFORE



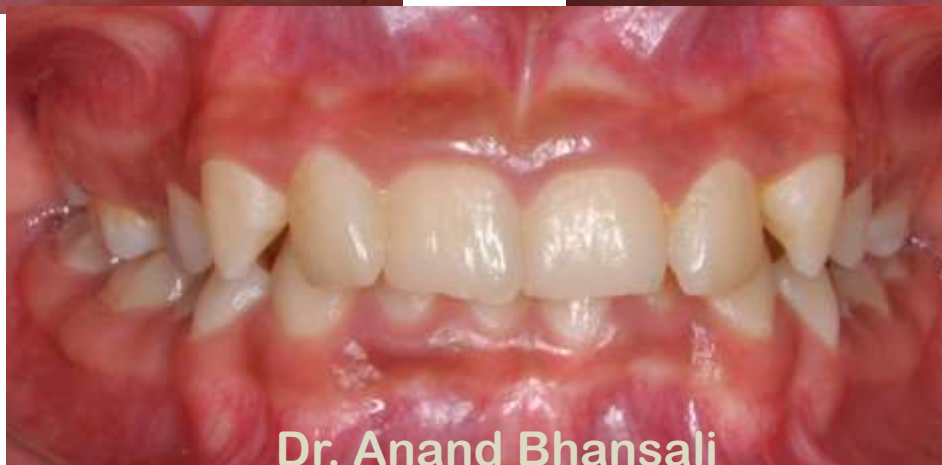

Dr. Anand Bhansali

**INTRAORAL
PHOTOGRAPH**



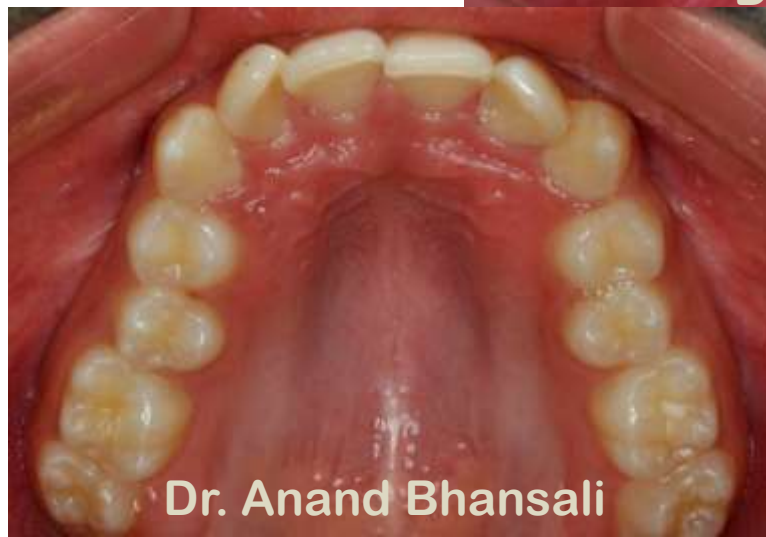

Dr. Anand Bhansali



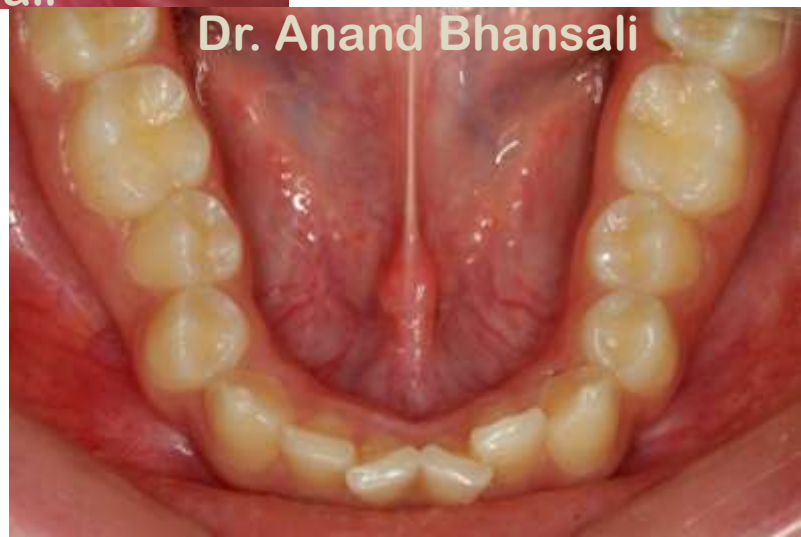

Dr. Anand Bhansali



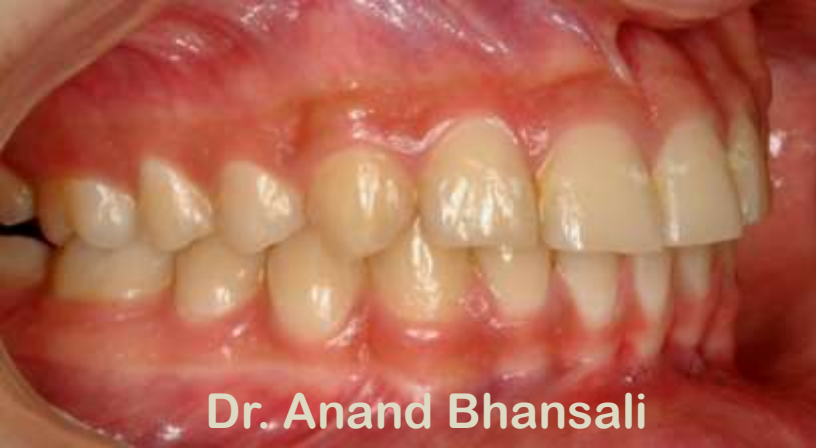

Dr. Anand Bhansali



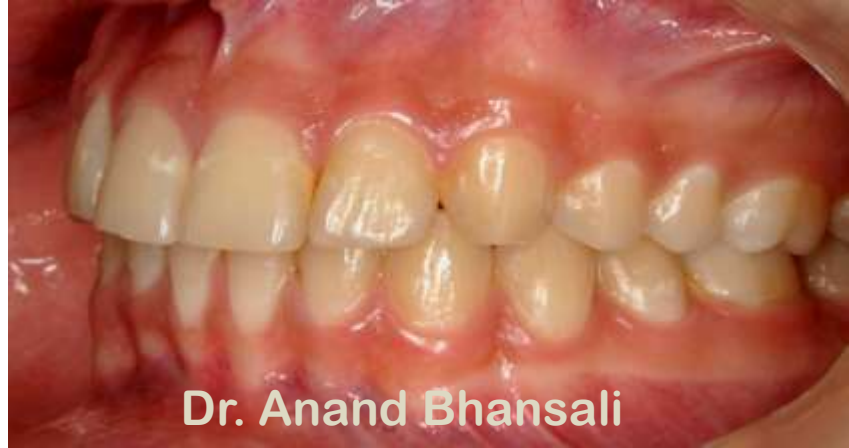

Dr. Anand Bhansali

AFTER



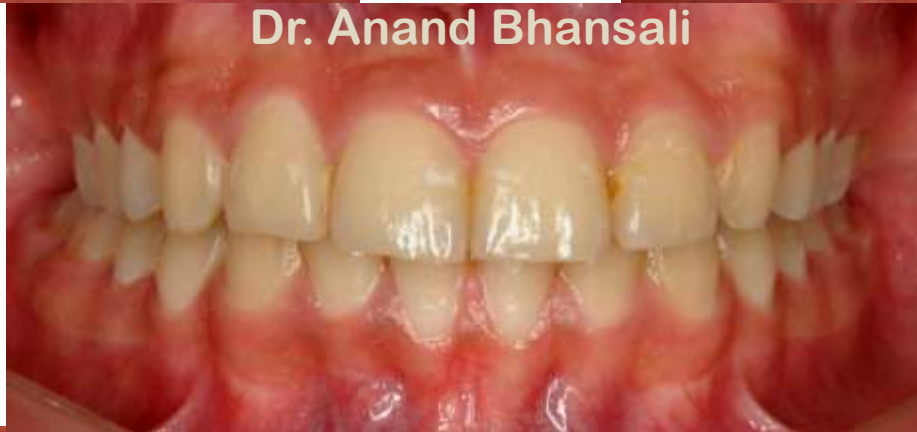

Dr. Anand Bhansali

**INTRAORAL
PHOTOGRAPHS**



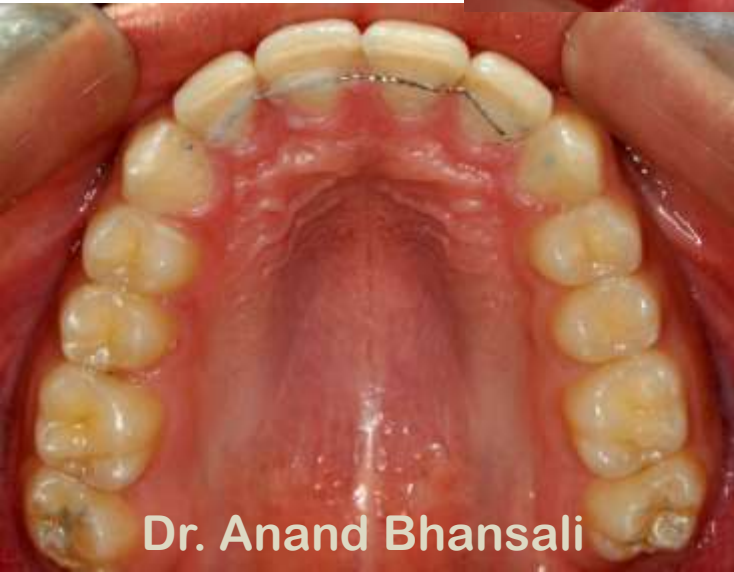

Dr. Anand Bhansali



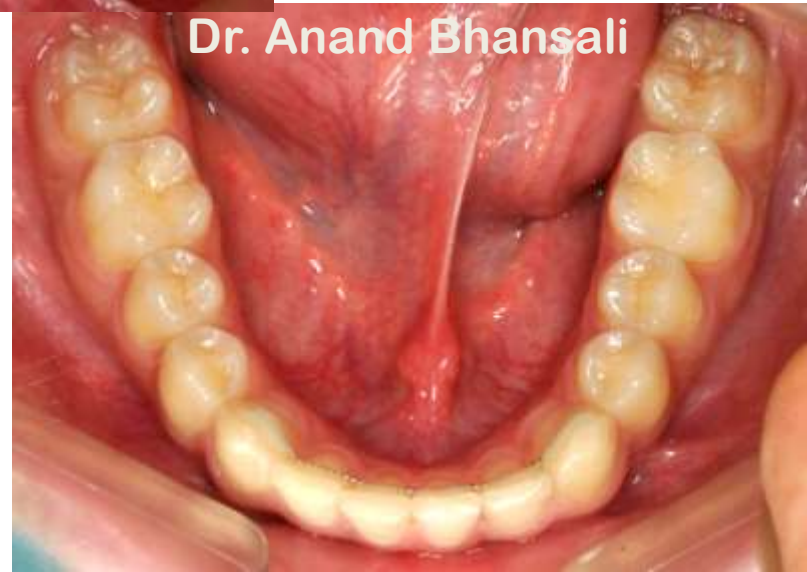

Dr. Anand Bhansali