PRE- TREATMENT EXTRAORAL PHOTOGRAPHS



PRE- TREATMENT EXTRAORAL PHOTOGRAPHS





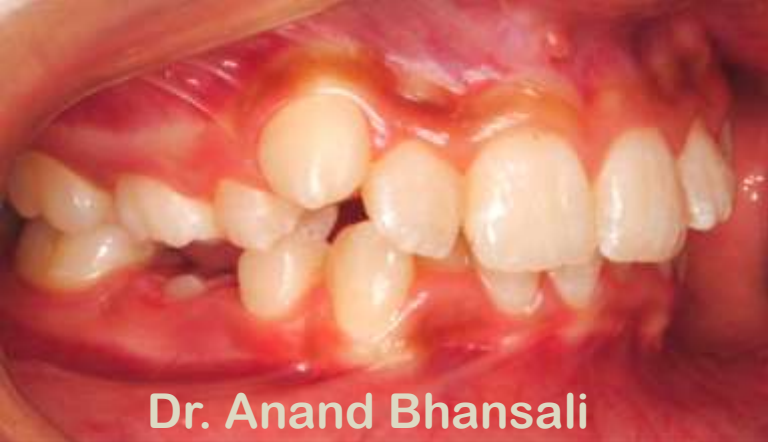

Dr. Anand Bhansali



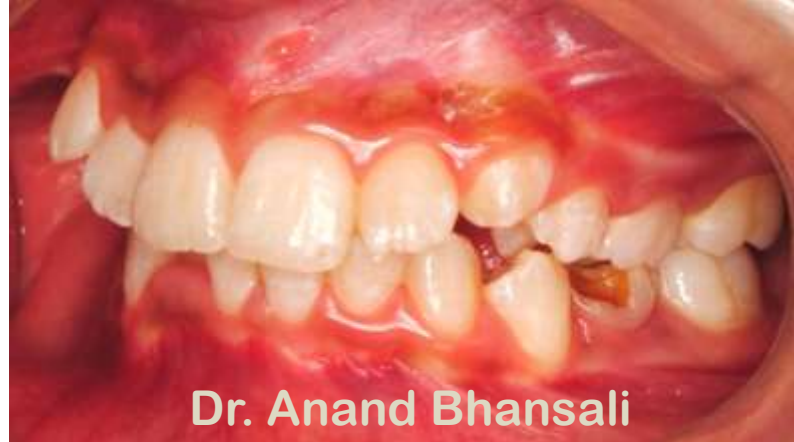

Dr. Anand Bhansali

**PRE-
TREATMENT**



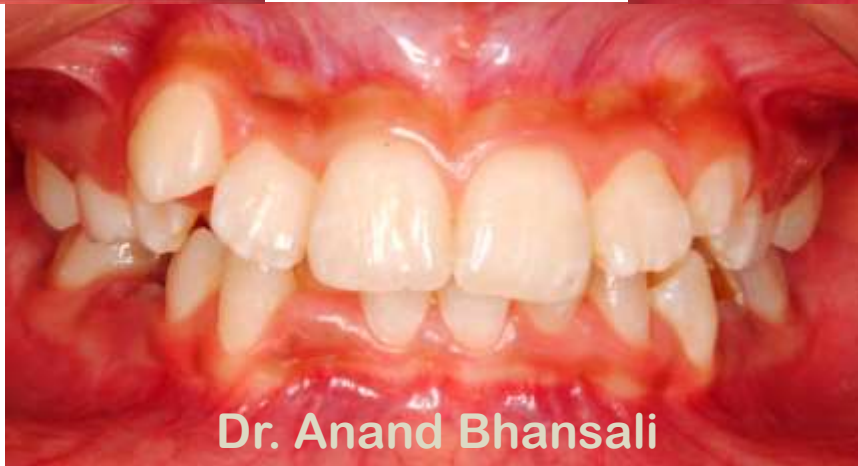

Dr. Anand Bhansali

**Dr. Anand
Bhansali**



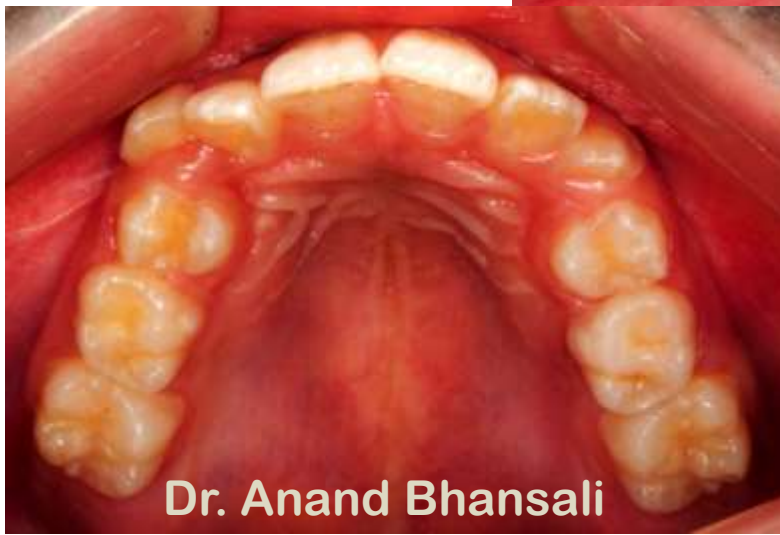

Dr. Anand Bhansali



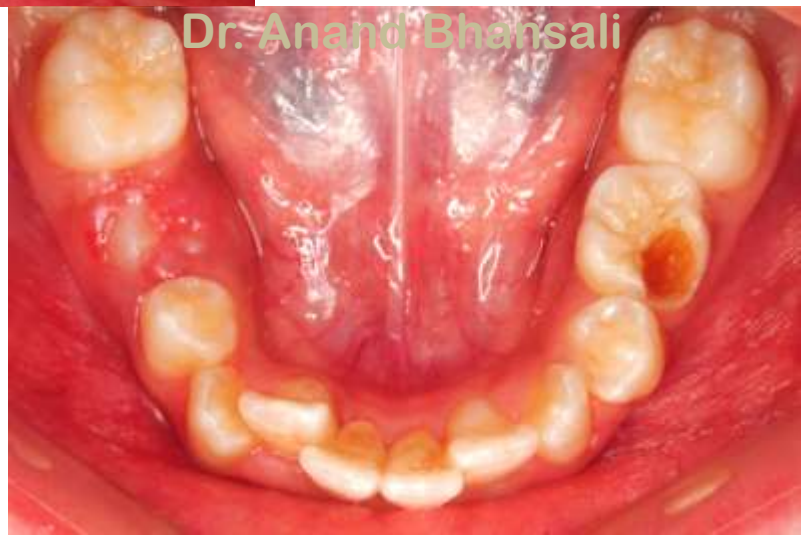

Dr. Anand Bhansali



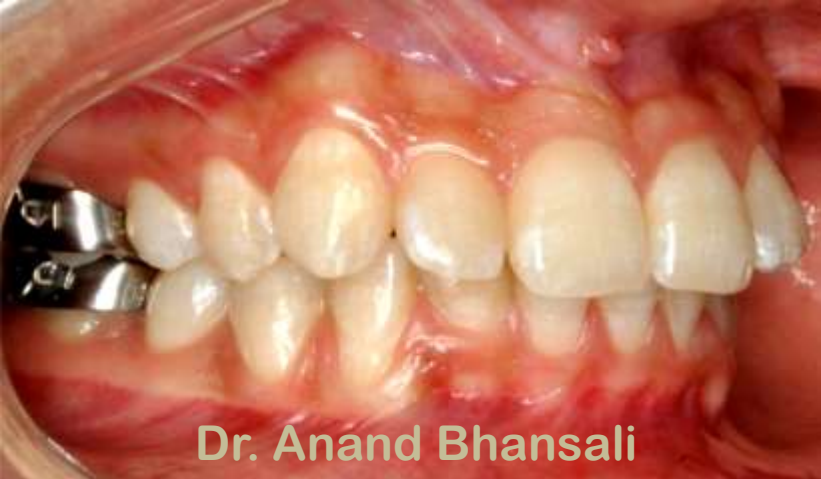

Dr. Anand Bhansali



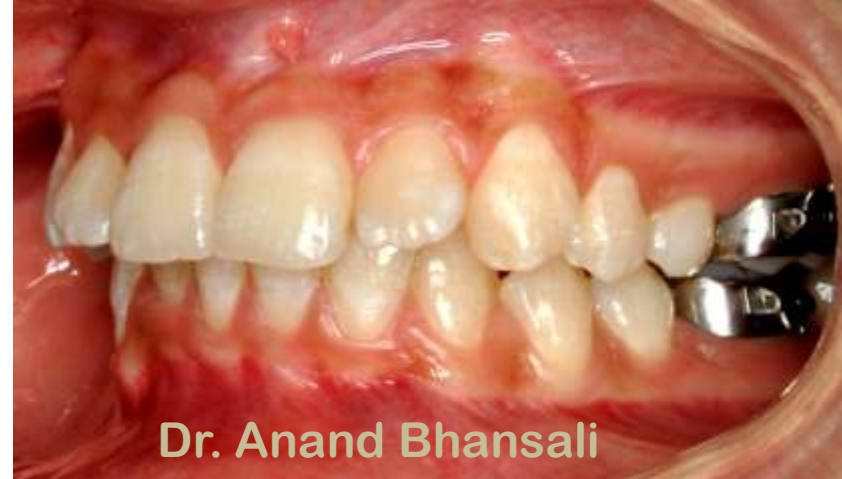

Dr. Anand Bhansali

**END OF
PHASE I**



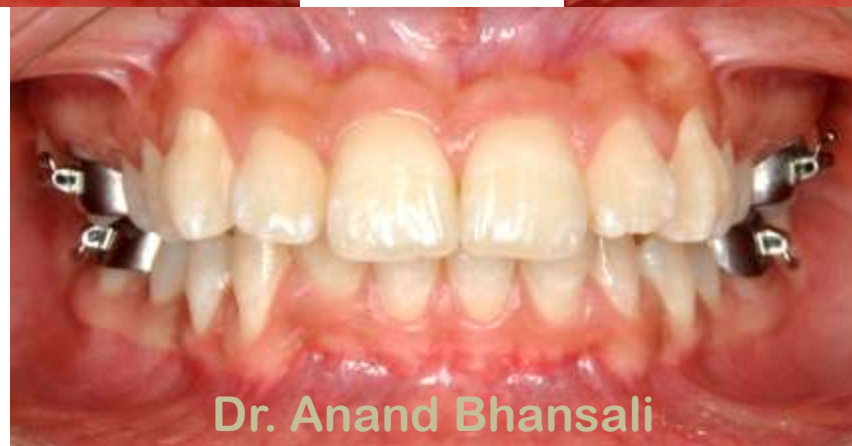

Dr. Anand Bhansali

**NANCE PALATAL
APPLIANCE
AND LINGUAL
ARCH**

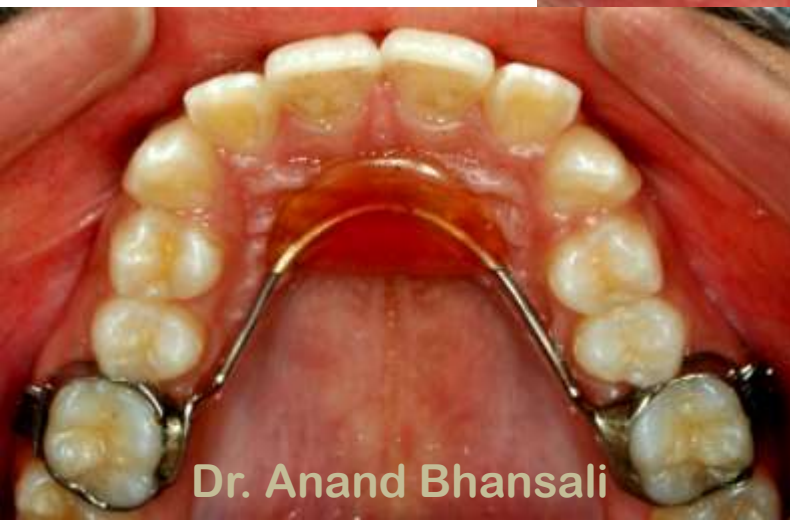

Dr. Anand Bhansali

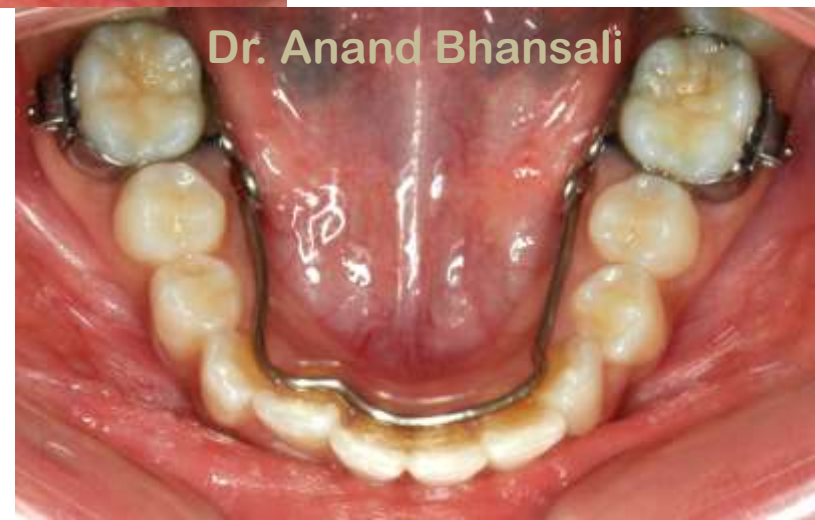

Dr. Anand Bhansali

END OF PHASE I



END OF PHASE I

POST- TREATMENT EXTRAORAL PHOTOGRAPHS



Dr. Anand Bhansali

A post-treatment extraoral photograph of a patient with dark hair pulled back. The patient has a neutral expression. A black rectangular box with the text "Dr. Anand Bhansali" is superimposed over the eyes. The patient is wearing a white shirt with a colorful pattern.



Dr. Anand Bhansali

A post-treatment extraoral photograph of the same patient, smiling. The smile shows the teeth. A black rectangular box with the text "Dr. Anand Bhansali" is superimposed over the eyes. The patient is wearing the same white shirt with a colorful pattern.

POST- TREATMENT EXTRAORAL PHOTOGRAPHS





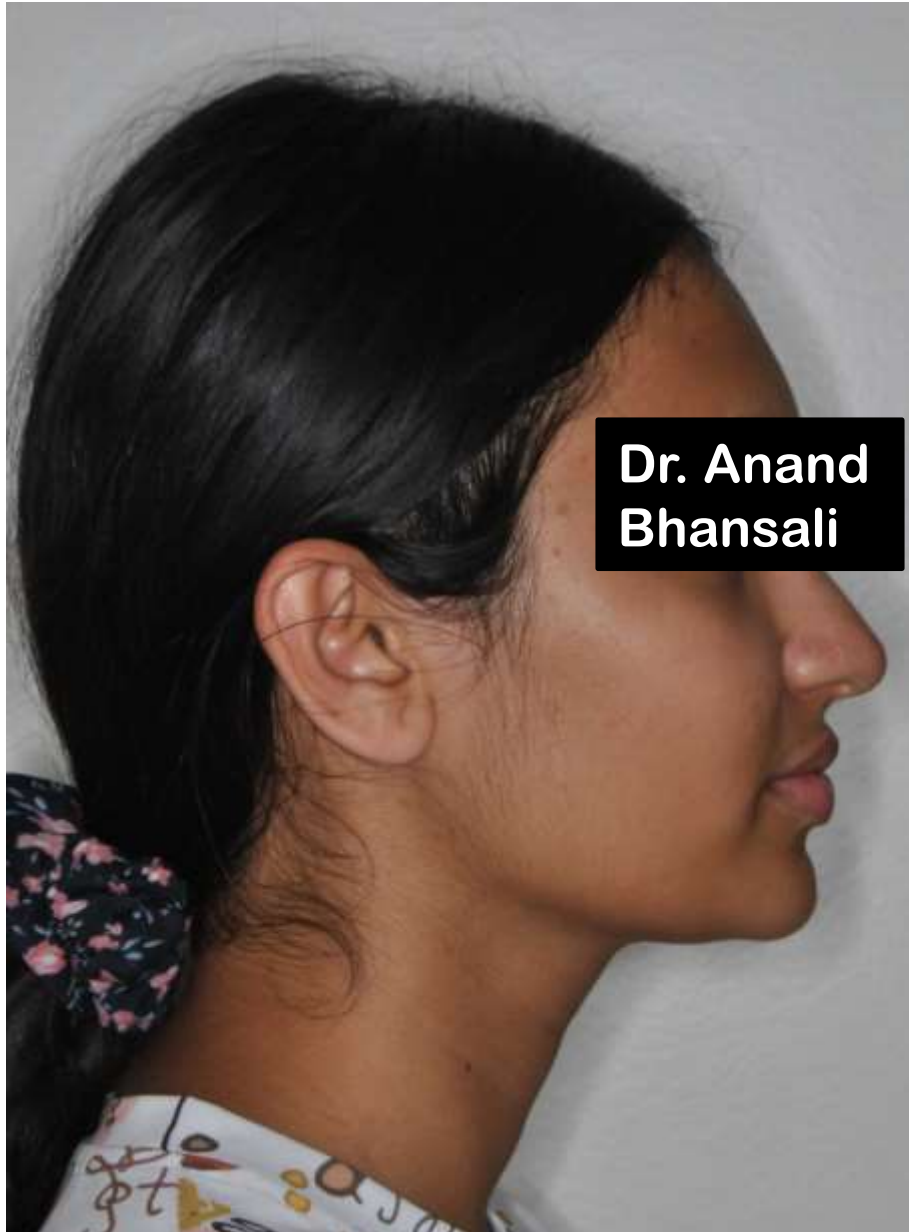

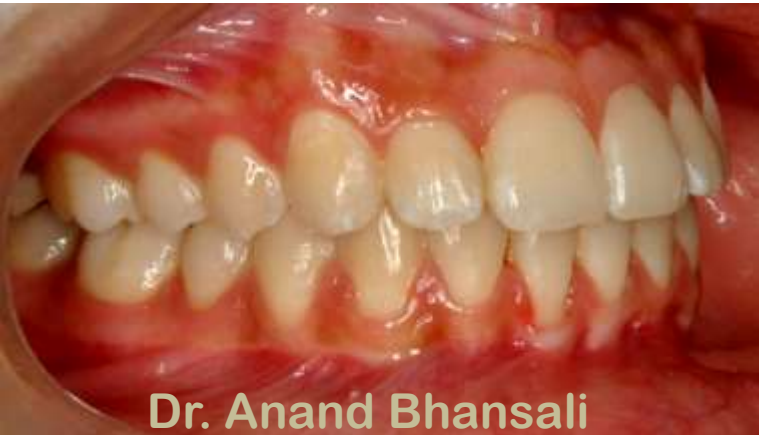

Dr. Anand Bhansali



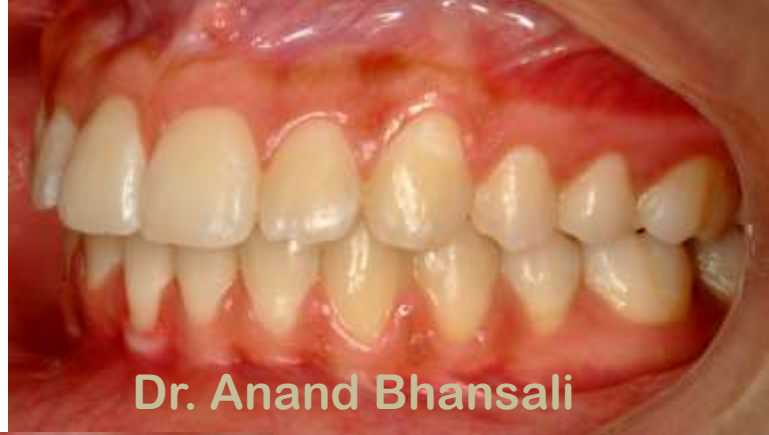

Dr. Anand Bhansali

POST-
TREATMENT



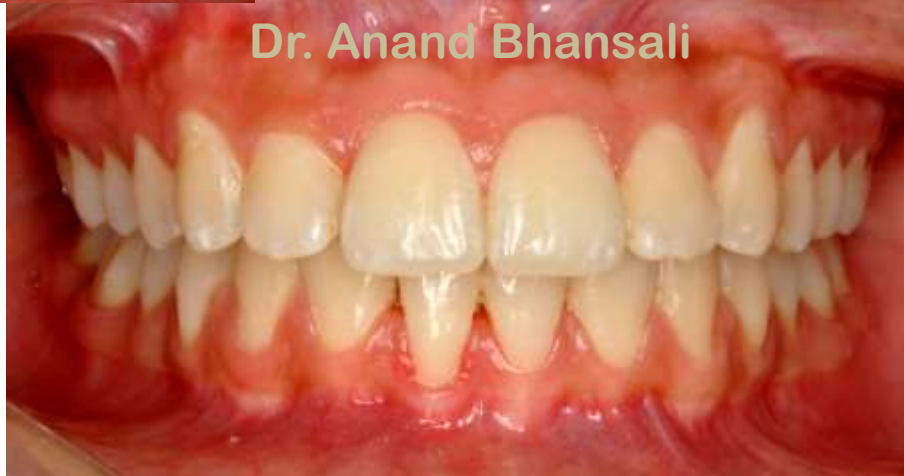

Dr. Anand Bhansali

Dr. Anand
Bhansali

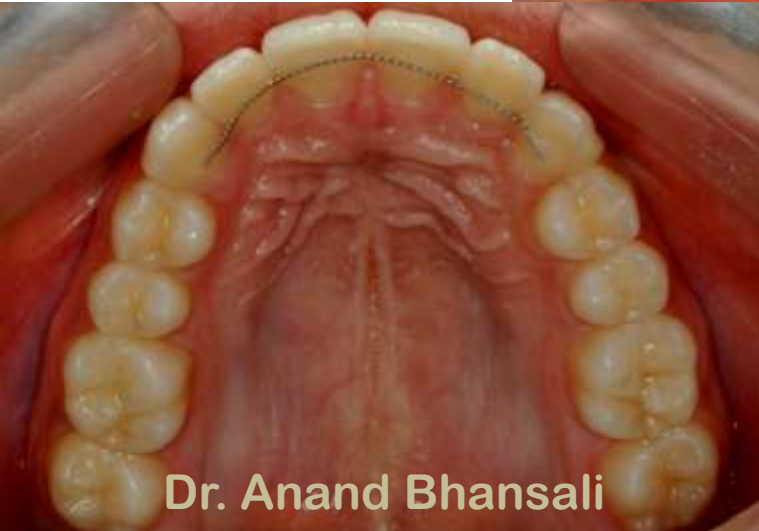

Dr. Anand Bhansali

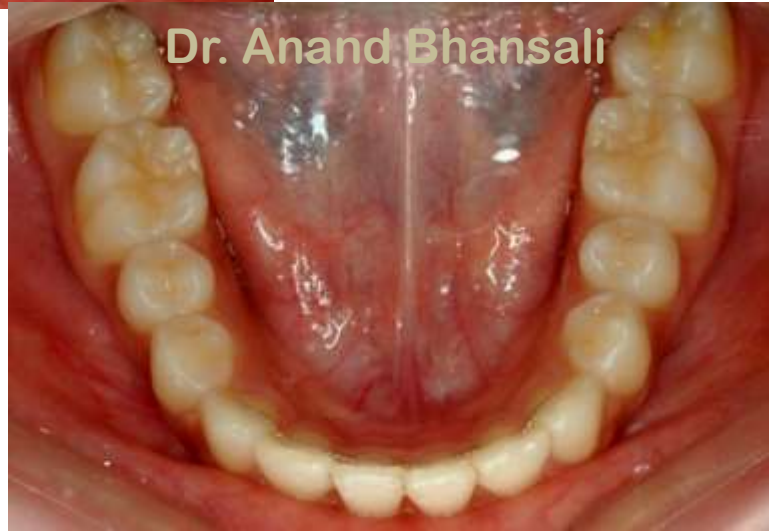

Dr. Anand Bhansali

BEFORE



AFTER



BEFORE



AFTER



BEFORE



AFTER



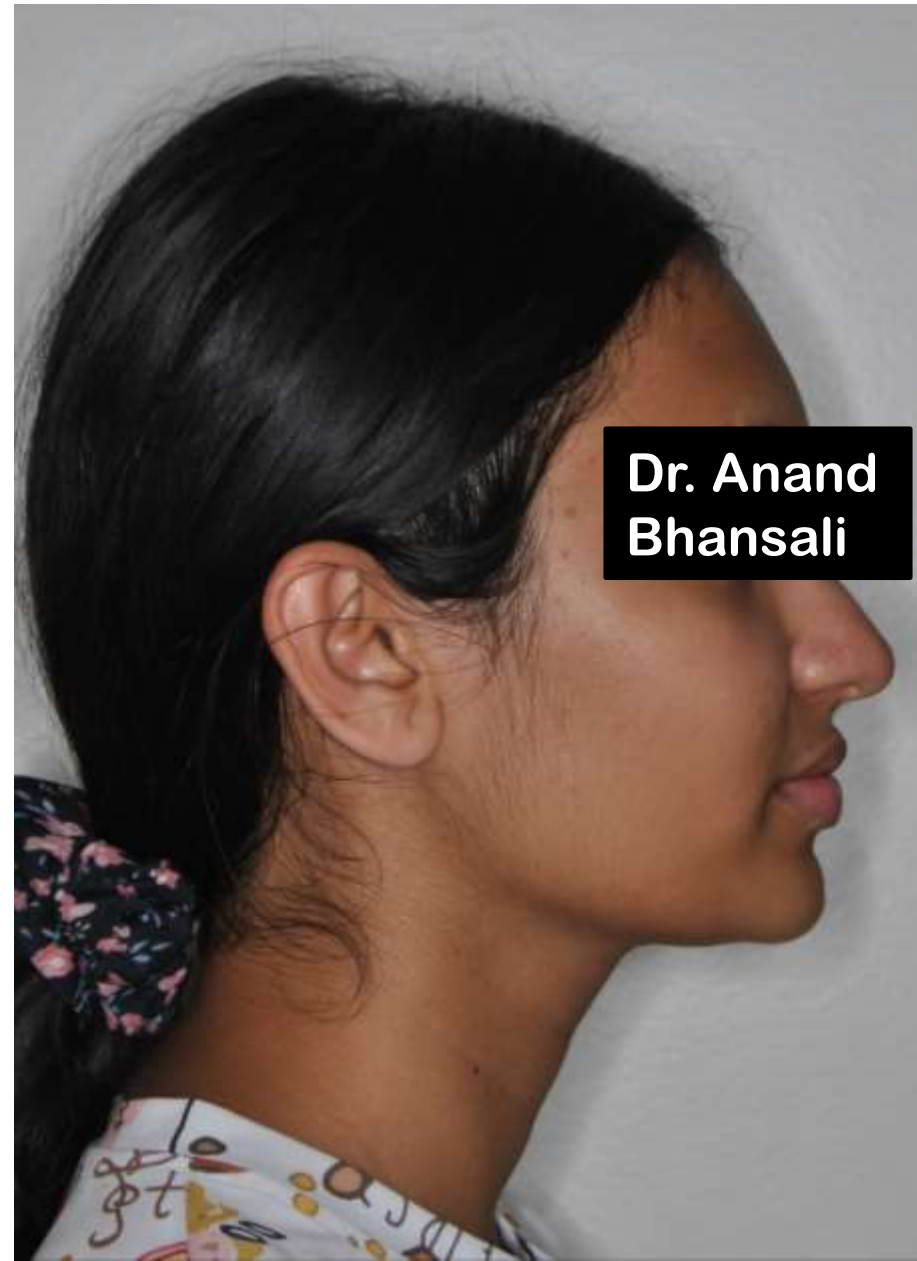

BEFORE



AFTER

